

**CROSSBITE AND
FROGGY MOUTH**
Dr. Samama



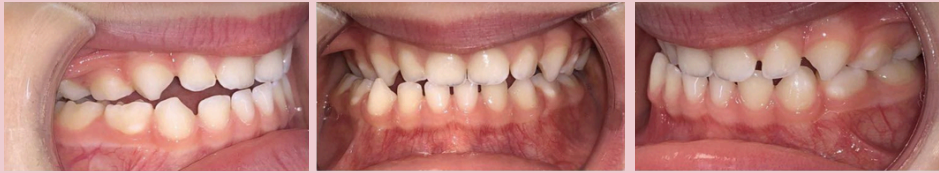

IMPROVEMENT IN THE TRANSVERSE OCCLUSION OF A PATIENT AFTER WEARING FROGGY MOUTH FOR MYOFUNCTIONAL REHABILITATION. AFTER A PERIOD OF SIX MONTHS, THE OCCLUSION IS NORMALIZED, RESULTS WITHOUT APPLIANCES, FIXED OR REMOVABLE.



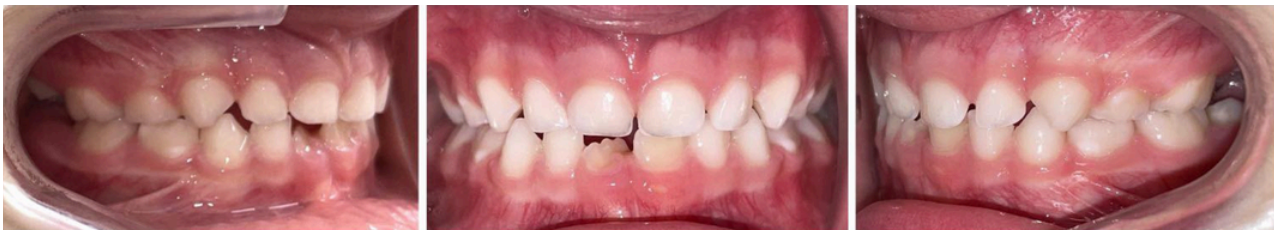

FROGGY MOUTH